

Latin Comparative Pathology Group

The Latin Subdivision of the CL Davis Foundation

Diagnostic Exercise

Case #: 6 Month: February Year: 2011

Contributor: Federico Cifuentes, MV, MS; Universidad de Chile.

Clinical History: 5 year old, male castrated, domestic short hair cat with a history of 2 months of inappetance, weight losing and swelling of the nose and surrounding soft tissue (see gross images below).

Laboratory Findings: Cultures were negative for bacteria and fungi.

Necropsy Findings: Not available

Gross image: Follow-up questions: Two possible causes, associated lesions in other organs.



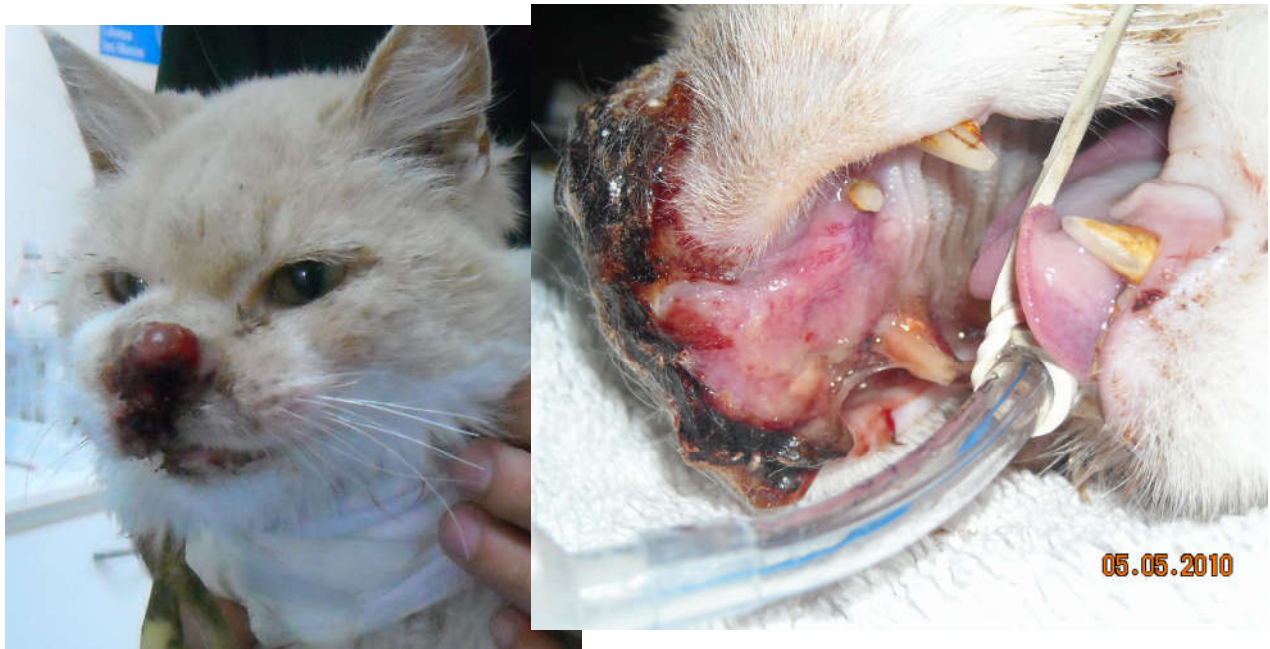

Please send your comments/questions to the whole LCPG list by hitting "reply to all".

A final document containing this material with answers and a brief discussion will be posted on the C. L. Davis website by the end of the current month (http://www.cldavis.org/lcpg_english.html).