



Latin Comparative Pathology Group

The Latin Subdivision of the CL Davis Foundation

Diagnostic Exercise

Case #: 32 Month: May Year: 2013

Contributor: Heitor Flavio Ferrari, DVM PhD; Maria Cecilia Rui Luvizotto, DVM PhD - Universidade Estadual de Sao Paulo, Aracatuba - SP, Brazil

Clinical History: 10-year-old male castrated horse presented with a 3-month history of ulcerated wound on the ventral abdomen.



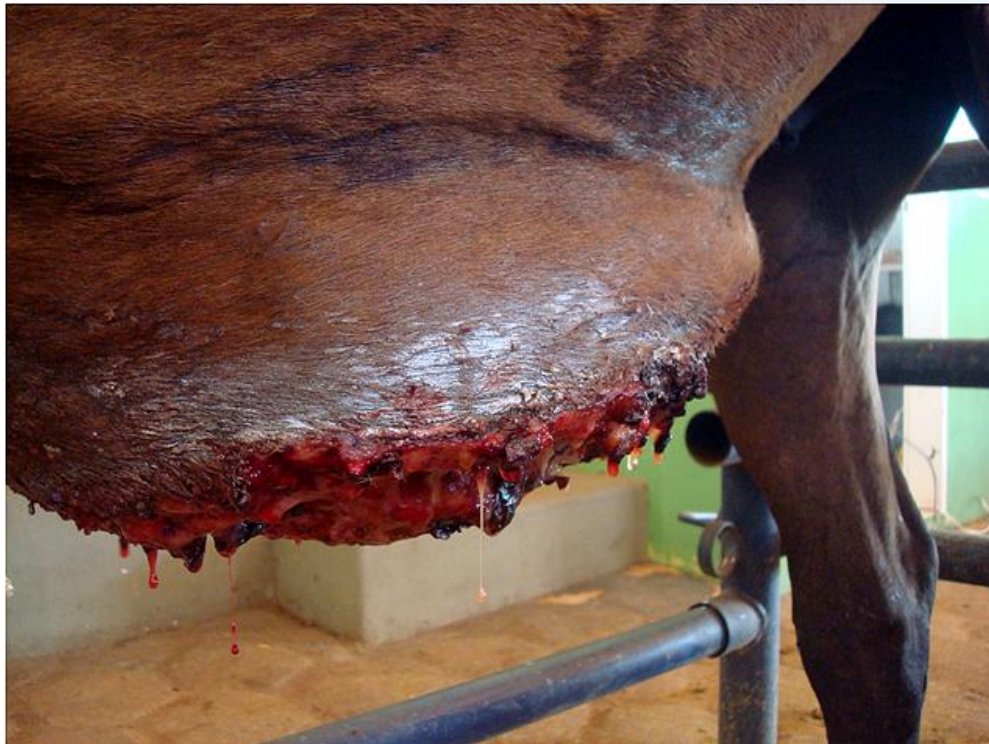

Follow-up questions: Morphologic diagnosis, histological appearance, etiology, etiological diagnosis

Please send your comments/questions to the whole LCPG list by hitting "reply to all".

A final document containing this material with answers and a brief discussion will be posted on the C. L. Davis website by the end of the current month (http://www.cldavis.org/lcpg_english.html).